Pig Anatomy

Anatomía del Cerdo



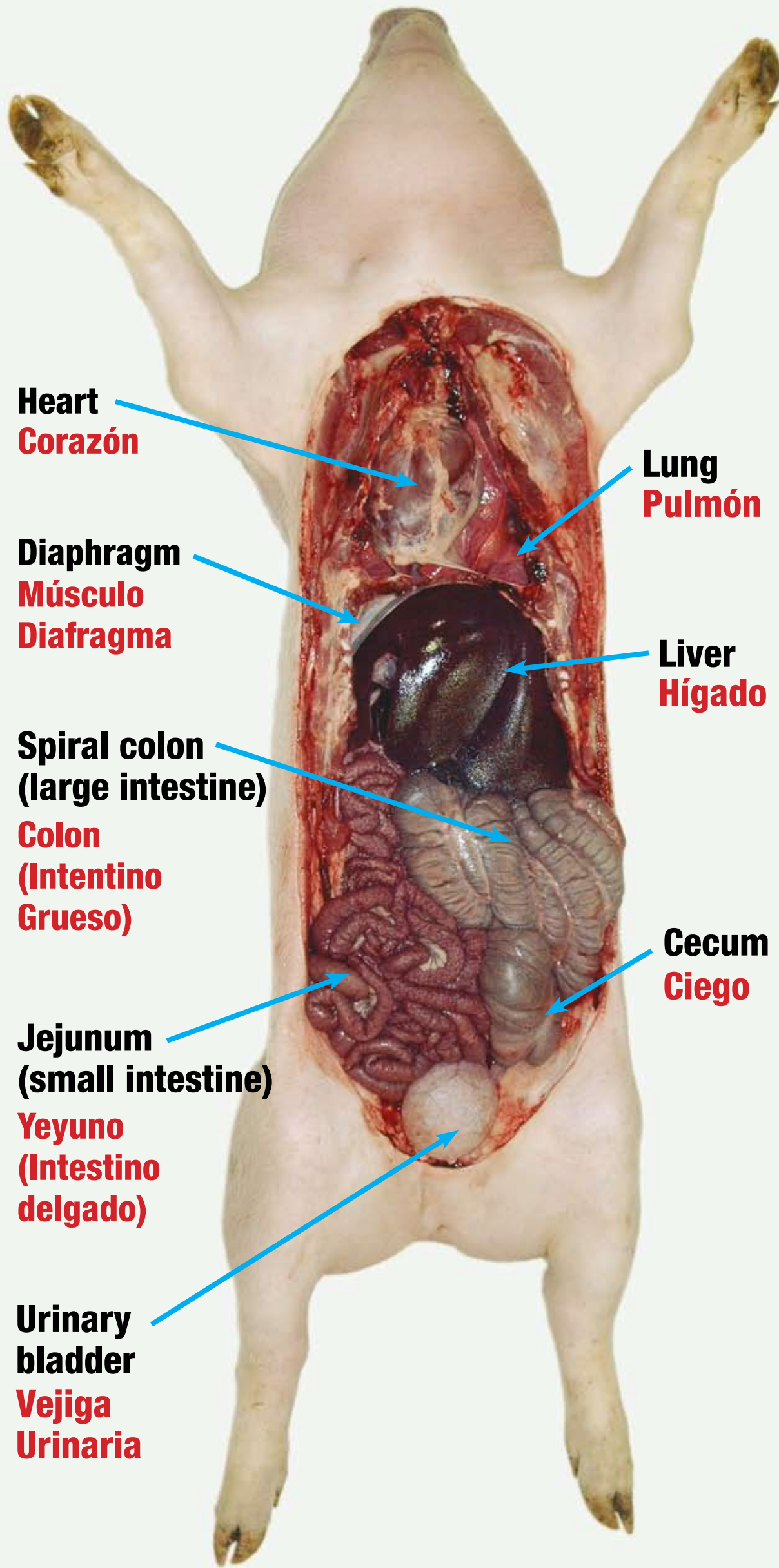

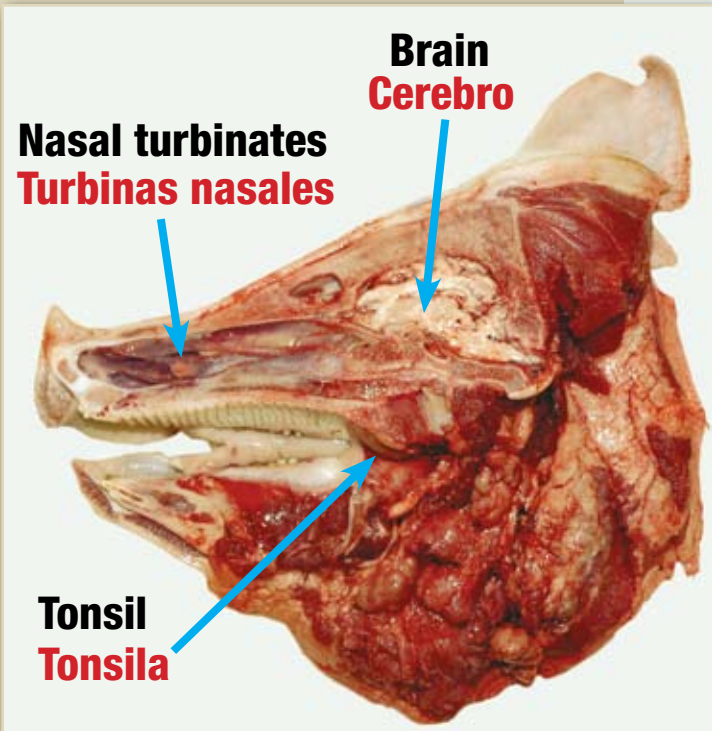

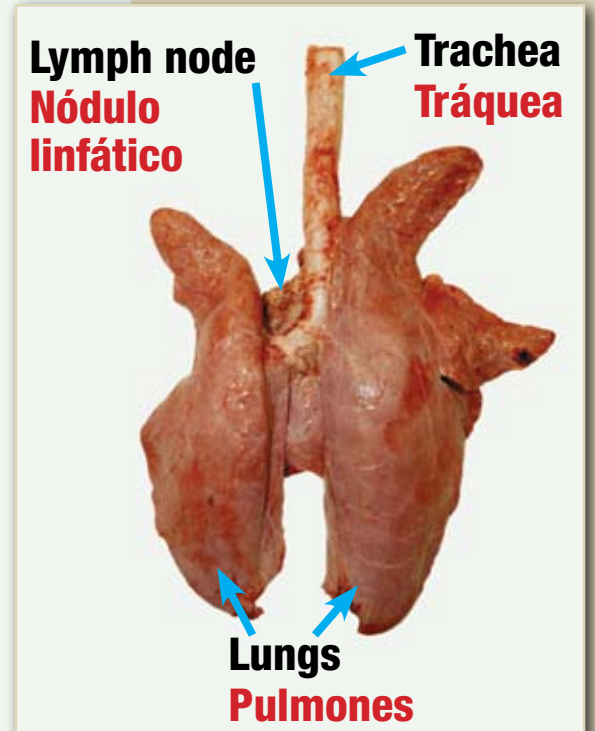

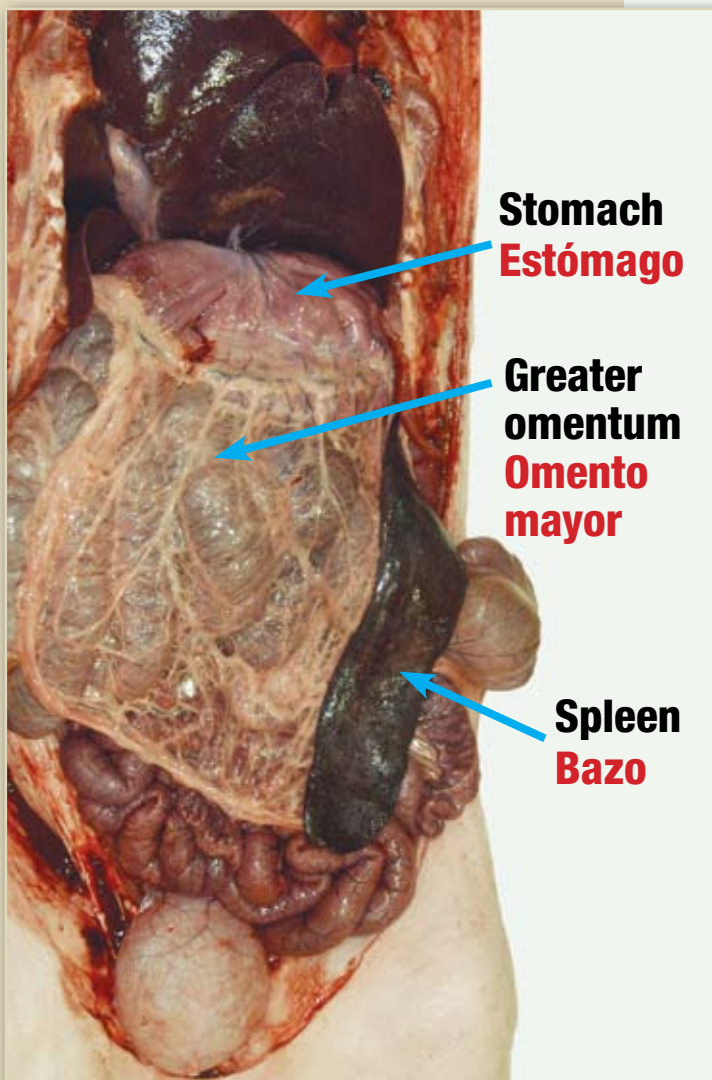

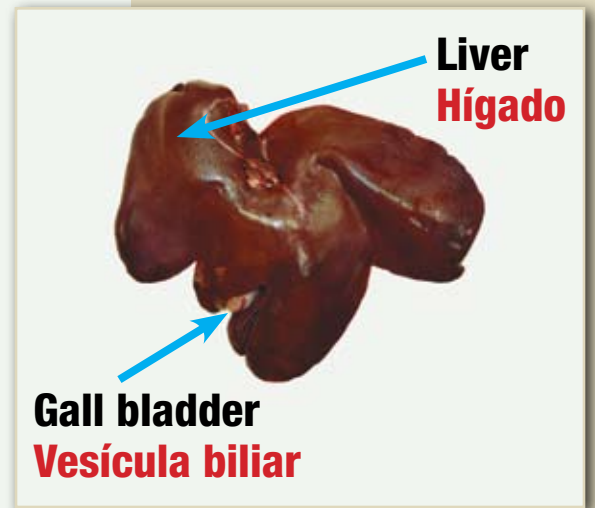

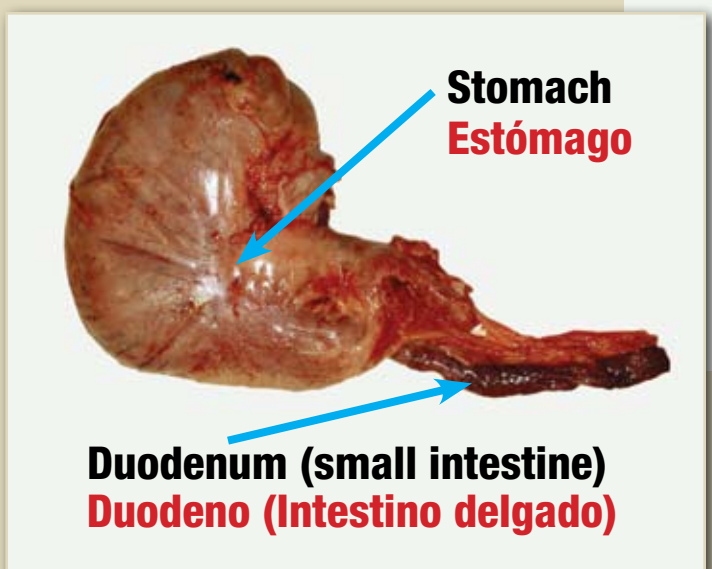

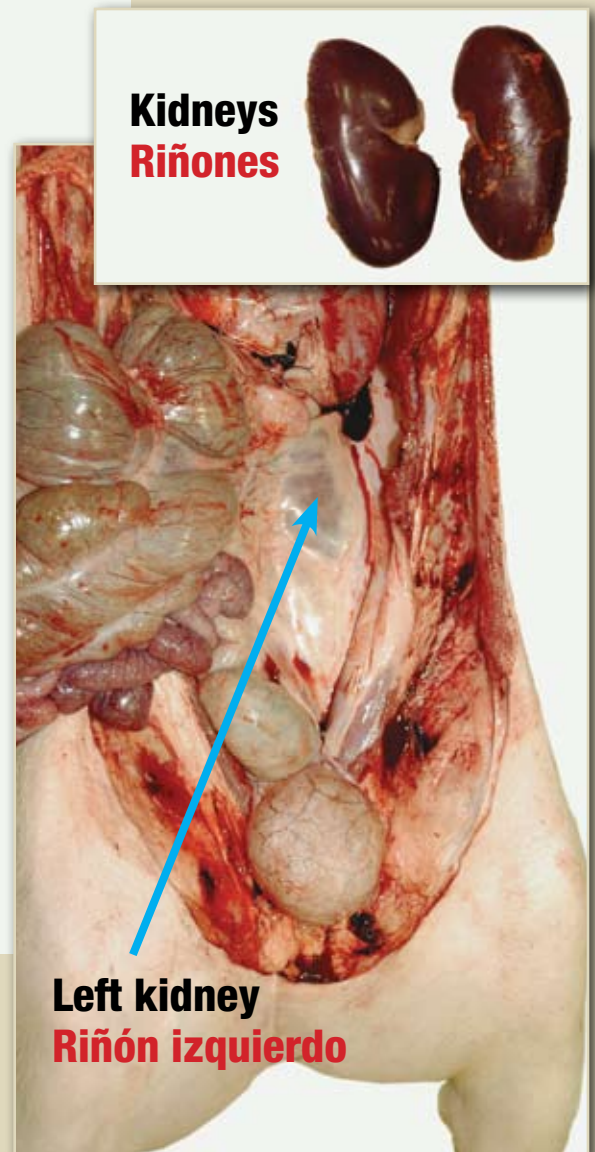

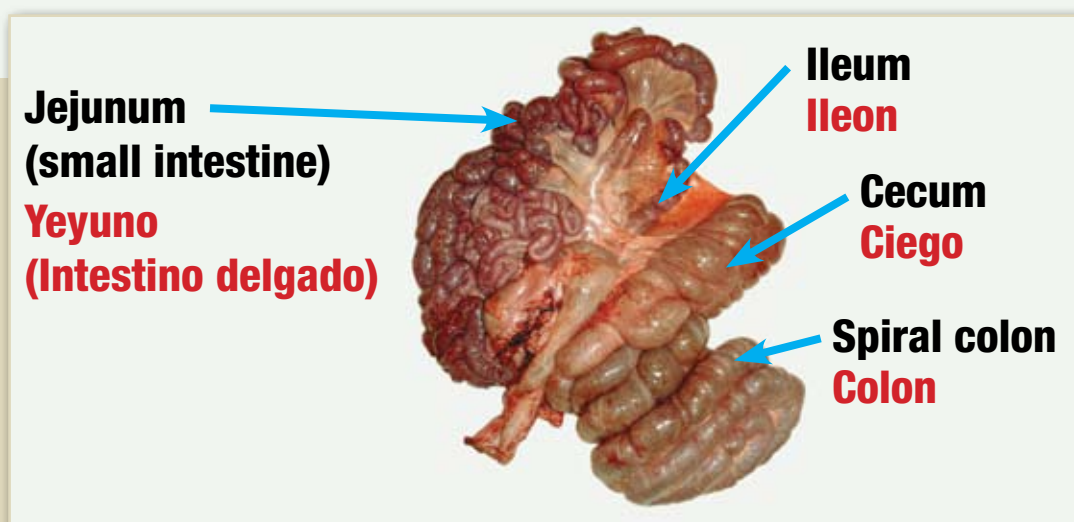

Photos taken at the Minnesota Veterinary Diagnostic Laboratory by Dennis Wolf.

The terms in red are Spanish
Los términos en rojo están en español

Sponsored by



Pfizer Animal Health


UNIVERSITY OF MINNESOTA
College of Veterinary Medicine

Produced and published by

National Hog Farmer

GSW07016